www.jmscr.igmpublication.org Impact Factor (SJIF): 6.379

Index Copernicus Value: 71.58

ISSN (e)-2347-176x ISSN (p) 2455-0450

crossref DOI: https://dx.doi.org/10.18535/jmscr/v6i2.88



Original Research Article

A Cross Sectional Study on X-Ray Pattern of Patients of Pulmonary Tuberculosis with Diabetes Mellitus in a Tertiary Care Hospital in Tripura

Authors:

Somnath Das¹, Sukanta Sen², Ankita Debnath³, Pritha Das⁴, Sumitra Basuthakur⁵, Prabir Kumar Saha⁶, Chinmoy Biswas⁷

¹Assistant Professor, Department of Pulmonary Medicine, Tripura Medical College & Dr. B.R. Ambedkar Memorial Teaching Hospital, Hapania, Tripura 799014

²Associate Professor, Department of Pharmacology, ICARE Institute of Medical Sciences & Research, Haldia, West Bengal 721645

³Junior Resident, Department of Pulmonary Medicine, Tripura Medical College & Dr. B.R. Ambedkar Memorial Teaching Hospital, Hapania, Tripura 799014

⁴PhD Research Scholar, Department of Human Physiology, Tripura University, Suryamani Nagar, Tripura 799022 ⁵Professor and Head, Department of Chest and Respiratory Care Medicine, Medical College & Hospital, 88, College Street, Kolkata, West Bengal 700073

⁶Professor, Department of ENT, Tripura Medical College & Dr. B.R. Ambedkar Memorial Teaching Hospital, Hapania, Tripura 799014

⁷Professor, Department of Biochemistry, Tripura Medical College & Dr. B.R. Ambedkar Memorial Teaching Hospital, Hapania, Tripura 799014

Correspondence:

Dr Sukanta Sen

Department of Pharmacology, ICARE Institute of Medical Sciences & Research, Haldia, West Bengal 721645 Ph: +91- 8420532336 (M), Email: drsukant@gmail.com

Abstract

Background: Diabetes prevalence has increased worldwide as a result of population ageing, urbanisation, changes in diet and reduced physical activity patterns resulting in increasing obesity. The prevalence of TB-DM is higher in low- and middle-income countries where TB and DM are most prevalent.

Methodology: In this cross sectional hospital based observational study, 60 X-rays has been studied who had pulmonary tuberculosis and diabetes mellitus both.

Results: The X-ray pattern of TB patients who are suffering from diabetes mellitus are cavitary lesion 25(41.66%), infiltration in 15(25%), consolidation 11(18.3%), non-homogenous opacity found in 8(13.3%) and miliary shadow found in 1(1.6%) patients. 20(33%) patients had the X-Ray abnormality involving only single zone. About 15(25%) patients had abnormality in 2 zone. Nine (15%) patients had x-ray abnormality in 3 zones. Four (6.6%) patients had abnormal x-ray in 4 zones. Eight patients had bilateral extensive involvement of lung affecting all six zones. The involvement of lung by cavity was more significantly associated with the young group (<50 years) compare to the elderly age group (p) value (<0.001). The non-homogenous opacity was significantly found in younger age group (p) (p)

Conclusion: In this study it is found that there is a significant association between the elderly age group patients and the development of lower lung field tuberculosis (p<0.001).

Keywords: Pulmonary Tuberculosis, Diabetes Mellitus, X-ray pattern.

Introduction

India continues to be the highest TB burden country in the world in terms of incidence.¹ Mortality due to TB is the third leading cause of years of life lost in the country. The estimated incidence is 2.8 million cases. Almost 40% of the population of India are infected with tuberculosis. They will develop TB diseases when their immunity is suppressed. Among the medical conditions which cause immunosuppression, diabetes is one of them.² There is a statistically proven strong association of Tuberculosis among diabetic patients. [3, 4, 5] The magnitude is as high as two to five folds. 6,7 In some studies it is found that the prevalence of diabetes in TB patients is as high as 29%.8 The control of tuberculosis is challenging because of the expected rise in number of diabetic patients by 2030.9 The effect of diabetes on tuberculosis is grave. Diabetic patients are in increased risk of developing TB. Xray is widely available in hospitals. So x-ray finding should be studied in a scientific way for better understanding of the TB. The pattern of Xray involvement in TB diabetic patients carries a The X-ray pattern of great importance. tuberculosis is studied extensively, but the x-ray pattern of TB patients with diabetes mellitus has not been widely studied. The limited number of studies shows the predominance of lower lung field tuberculosis while other studies did not find any difference with the patients with Tuberculosis alone. 10, 11 As the scientists are now predicting of an explosion of numbers of diabetic patients by 2030, India has to be ready to combat the large number of TB patients which is expected to increase simultaneously. The existing health care facility should be improved. The level of awareness should be increased. Case detection may be increased by doing a chest x-ray which is easily available in hospitals.

Materials and Methods

Study Design: Cross sectional observational

study

Study Area: Department of Chest Medicine, TMC & DR BRAM Teaching Hospital, Hapania, Agartala.

Study Population: Patient attending outdoor as well as indoor, Dept.of Chest Medicine, TMC & DR BRAM Teaching Hospital, Hapania, Agartala. **Study Period:** November 2016 to December 2017

Sample Size: 60 cases

Parameter Used:

- Chest X ray PA View digital.
- Sputum ZN stain
- Blood sugar- fasting and post-prandial

Study Technique: For this study the inclusion criteria is patient's age more than 18 years and a patient who was diagnosed with Pulmonary Tuberculosis with diabetes mellitus. Exclusion criteria were patients having human immunodeficiency virus (HIV) infection, involved site is other than lungs, previous history of pulmonary tuberculosis, pregnancy, haemoptysis, previous history of lung resection surgery. Pulmonary tuberculosis was confirmed by the presence of Acid fast bacilli in sputum smear microscopy. The ZN staining technique and the reporting of sputum reports were done according to RNTCP guideline. Diabetes mellitus was diagnosed by blood test. Patient's blood sample were collected and sent for fasting blood sugar and post-prandial blood sugar. American diabetic association guideline is followed for confirmation of the diagnosis of diabetes. All the who were diagnosed with patients tuberculosis and Diabetes are taken as a subject for this study. All the subjects were then advised to do a Chest X-ray PA view (digital). The findings of the x-rays were noted.

Statistical Analysis: The data collected are then tabulated in MS-Excel. Fisher's exact test was used to determined p value with 95% confidence interval.

Results

Table 1: Result of X-ray pattern in TB patients with diabetes mellitus and the concerned p value

	Total	%	<50 YRS (N=26)	>50 YRS (N=34)	P
Cavity	25	41.66	18	7	< 0.001
Infiltration	15	25	9	6	0.08
Consolidation	11	18.33	7	4	0.18
Non-homogenous	8	13.33	6	2	0.05
opacity					
Military TB	1	1.66	1	0	0.43
LLFTB	40	66.67%	10	30	< 0.001

A total of 60 patients participated in this study. Out of this, males are 40 (66.6%) and 20 (33.33%) female. The X-ray pattern of TB patients who are suffering from diabetes mellitus are cavitary

lesion 25 (41.66%), infiltration in 15 (25%), consolidation 11 (18.3%), non-homogenous opacity found in 8 (13.3%) and miliary shadow found in 1 (1.6%) patients [Table 2].

Table 2: Distribution of X-ray pattern among study participants

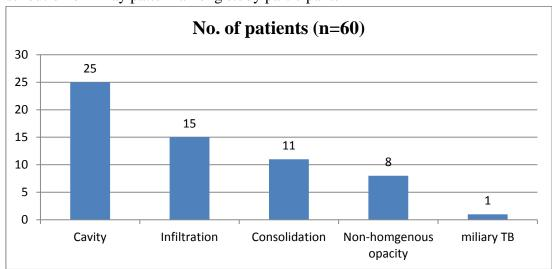

Twenty six patients had the age below 50 years of age and 34 patients had the age more than 50 years. Table 3 shows the number of zones affected by tuberculosis in chest X-ray. About 20 (33%) patients had the X-Ray abnormality involving only single zone. About 15 patients had

abnormality in 2 zone. 9 patients had x-ray abnormality in 3 zones. Four patients had abnormal X-ray in 4 zones. 3 patients had abnormality in 5 zones. Eight patients had bilateral extensive involvement of lung affecting all six zones.

Table 3: The distribution of abnormality in different zones

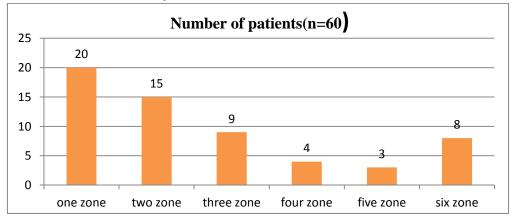

A total of 40 patients had tuberculosis involved the lower lung field, while 20 patients had tuberculosis involved upper lung field. The involvement of lung by cavity was more significantly associated with the young group (<50 years) compare to the elderly age group (p

value <0.001). The non-homogenous opacity was significantly found in younger age group (p= 0.05). However, infiltration (p=0.08),

consolidation (p=0.18) and miliary TB (p=0.43) was not significantly associated with any age group (Table 4).

Table 4: The distribution of cavity among study participants

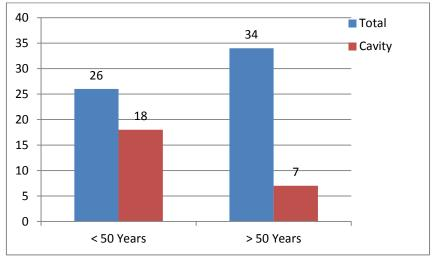

Table 5 denotes that there is a significant association between the elderly age group patients

and the development of Lower lung field tuberculosis (p<0.001).

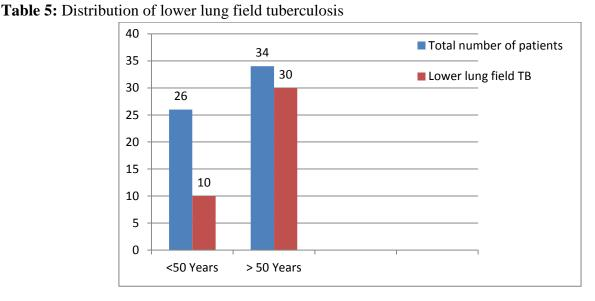

Discussion

In this study, it is found that, most of the study population are male (66.67%). Most of the study population aged more than 50 years of age. The x-ray pattern of the TB patients with diabetes mellitus showed that, most of the patients (66.6%) presented with a cavitary lesion. Another study done by Kouism Hatim et al. found that 53% patients presented with cavitary lesion who had TB and diabetes together. Another study done by Chaya BE found that 38% of the patients having a cavitary lesion in their chest x-ray. Similar study done by Mara Philina Pablo-villamor found that

28% of the TB patients with diabetes mellitus presented with cavitary lesion in chest X-Ray.¹⁴ In a study done by Anand K Patel, ten patients out of the 50 had cavitary disease. Cavitary lesions were more frequently confined to lower lung field (80%).¹⁵ Ibrahim kareem khalil in his study found that 60% of the patients are having cavitary lesion in X-ray.¹⁶

In this study 25% of the patients had infiltration in the x-ray. This result is corroborating with the report of the study done by Mara Philina Pablovillamor who found 28% are presented with infiltration. ¹³ Chaya BE also found a similar report

JMSCR Vol||06||Issue||02||Page 561-567||February

of 20% patients presented with infiltration in the chest X-ray. The result of consolidation (15%), non-homogenous opacity (13.3%) and miliary shadow (1.6%) are all corroborating with earlier studies.^{17, 18}

In this present study it was found that 66% of the patients had lower lung field tuberculosis. A similar study done by Anand K Patel also found that there was a higher involvement of lower lung field (84%) as compared to upper lung field (16%). Perez –guzman et al. Also found that patients with TB and diabetes have high proportion of lower lung lesions. In another study done by Kouismi Hatim, found that Involvement of basal segments of the lower lobes and cavitation occurred more frequently in TB patients with diabetes. Ibrahim Kareem Khalil in his study found that, 32% of the patients are having lower lung field tuberculosis.

In this study it was found that there is a significant association between the elderly age group (<50 years) and the development of lower lung field tuberculosis. There are other studies conducted in different part of the world favouring the occurrence of tuberculosis in the lower lung field of the diabetes patients. [19, 20, 21] The occurrence of consolidation, infiltration and miliary TB was not significantly associated with any gender or different age group.

It can be concluded that, the pattern of x-ray change in TB patients with diabetes mellitus can be different from normal TB patiens. Nissapatorn et al found no differences in the radiological among presentations 1,651 patients diabetes.²² A preponderance of cavitary and lower-zone disease have, however, been found in another study in diabetes.²³ Ikezoe et al. reported that 44% small cavities within tuberculosis lesions in diabetics.²⁴ With increasing patient age, basal distribution of disease and other atypical presentations may increase.¹⁹

As a traditional teaching, TB affects the upper lobe. A treating physician always searches for the typical upper lobe cavitary lesion for the diagnosis of TB. The atypical presentation in diabetic

patient overlooked as a case of pneumonia or malignancy. So a lower lobe predominant lesion like cavity, infiltration or non-homogenous opacity should be dealt carefully. When suspected for TB, their sputum microscopy or molecular method should be applied to confirm the diagnosis of TB. An early case detection by X-ray may be rewarded by proper control of TB. A strict glycemic control ensures a better outcome.

There is still uncertainty as to whether DM affects clinical presentation of TB as more studies showed that there is no significant association as shown in this study. Although this study demonstrates the feasibility of screening for DM among patients with PTB, a multi-center study with a larger sample size must be conducted to more accurately measure the true prevalence of DM among patients with PTB and its implications on PTB treatment and outcomes

Conclusion

This study revealed that diabetes modifies the clinical and radiological picture of pulmonary tuberculosis. Diabetic patients are at higher risk of recurrence and extensive pulmonary involvement. Tuberculosis is associated with poor glycemic control. Diabetes changes the male: female ratio toward the side of male predominance. Lower lung field involvement is more common in diabetics who had pulmonary tubrculosis.

The atypical radiological images like lower lobe involvement, fanning out from hilum or pneumonia like picture could mask the diagnosis of tuberculosis in diabetic patients, making the clinician think of diagnostic possibilities other than tuberculosis, with a consequent delay in the administration of proper treatment, causing far advanced or disseminated TB. Patients with TB and diabetes usually have uncontrolled diabetes. In patients of TB, diabetes may get enmasked because of the stress and infection and patients started on ATT with rifampicin containing regimens may, require increased doses of oral hypoglycemics.

JMSCR Vol||06||Issue||02||Page 561-567||February

References

- 1. World health organisation global TB report 2017 www.who.int/tb/publications/global_repor t/en/. [Accessed on 30 Jan 2018]
- Revised National Tuberculosis Control Programme. Central TB division. Director General of health services. New Delhi. India. 2010. Module 1-4. https://tbcindia.gov.in/index1.php?lang=1 &level=1&sublinkid=4160&lid=2807
- 3. Dooley KE, Chaisson RE. Tuberculosis and diabetes mellitus: convergence of two epidemics. Lancet Infect Dis. 2009 Dec;9(12):737-46.
- 4. Barach J. Historical facts in diabetes mellitus. Ann Med Hist 1928;10:387.
- 5. Root H. The association of diabetes and tuberculosis. N Engl J Med 1934;210:1, 78.127.
- 6. Koziel H, Koziel MJ. Pulmonary complications of diabetes mellitus. Infect Dis Clin North Am 1995;9(1):65e90.
- 7. Jeon CY, Murray MB. Diabetes mellitus increases the risk of active tuberculosis: a systematic review of 13 observational studies. PLoS Med 2008;5(7):1091e101
- 8. Banerjee S, Banerjee M. Diabetes and tuberculosis interface. J Indian Med Assoc. 2005 Jun; 103(6):318, 320, 322 passim.
- World Health Organization (2006)
 Diabetes fact sheet No. 312. Available: http://www.who.int/mediacentre/factsheets / fs312/en/index.html. Accessed 12 Jan 2018.
- 10. Morris JT, Seaworth BJ, Mc Allister CK. Pulmonary tuberculosis in diabetics. Chest 1992; 102(2):539e41.
- 11. Umut S, Tosun GA, Yildirim N. Radiographic location of pulmonary tuberculosis in diabetic patients. Chest 1994;106(1):326.
- 12. Hatim K, Sanaa H, Eddine Pr B J. Pulmonary Tuberculosis and diabetes

- mellitus: radiological characteristics. International Journal of Technical Research and Application 2016;4(2):9-11.
- 13. Chaya BE, Vishwakumar SN. A study of pulmonary tuberculosis in diabetes mellitus and its clinicoradiological correlation. Indian Journal of Basic and Applied Medical Research; March 2015: 4(2):30-38.
- 14. Pablo-Villamor MP, Benedicto JP, Benedicto MTJU, Perez VM. Screening for diabetes mellitus in patients diagnosed with pulmonary tuberculosis. Philippine Journal of Internal Medicine. 2014; 52(4):1–9.
- 15. Patel AK, Rami KC, Ghanchi FD. Radiological presentation of patients of pulmonary tuberculosis with diabetes mellitus. Lung India. 2011 Jan;28(1):70.
- 16. Khalil IK. The relationship between tuberculosis and Diabetes Mellitus in patients. Al-Kufa Journal for Biology 2011; 3(1). Available at: http://www.uokufa.edu.iq/journals/index.php/ajb/article/view/711/620 [Accessed on 12 Jan 2018].
- 17. Kishan J, Garg K. Tuberculosis and Diabetes Mellitus: A Case Series of 100 Patients. SAARC J. Tuber. Lung Dis. HIV/AIDS 2010;7(2):34-38.
- 18. Ezung T, Devi NT, Singh NT, Singh TB. Pulmonary tuberculosis and diabetes mellitus--a study. J Indian Med Assoc. 2002 Jun;100(6):376, 378-9.
- 19. Perez-Guzman C, Torres-Cruz A, Villarreal-Velarde H, Vargas MH. Progressive age-related changes in pulmonary tuberculosis images and the effect of diabetes. Am J Respir Crit Care Med 2000; 162:1738-40.
- 20. Touré NO, Dia Kane Y, Diatta A, Ba Diop S, Niang A, Ndiaye EM et al. Tuberculose et diabète. Rev Mal Repir 2007;24:869-75.
- 21. Maâlej S, Belhaoui N, Bourguiba M, Mahouachi R, Chtourou A, Taktak S, et al.

- Pulmonary tuberculosis and diabetes: Retrospective study of 60 patients in Tunisia. La Presse Médicale January 2009; 38 (1):20-24.
- 22. Nissapatorn V, Kuppusamy I, Jamaiah I, et al. Tuberculosis in diabetic patients: a clinical perspective. Southeast Asian J Trop Med Public Health 2005;36(Suppl 4):213–220.
- 23. Pe´rez-Guzma´n C, Torres-Cruz A, Villarreal-Velarde H, et al. Atypical radiological images of pulmonary tuberculosis in 192 diabetic patients: a comparative study. Int J Tuberc Lung Dis 2001;5(5): 455–461.
- 24. Ikezoe J, Takeuchi N, Johkoh T, et al. CT appearance of pulmonary tuberculosis in diabetic and immunocompromised patients: comparison with patients who had no underlying disease. AJR Am J Roentgenol 1992;159(6): 1175–1179.