2017

www.jmscr.igmpublication.org Impact Factor 5.84 Index Copernicus Value: 83.27 ISSN (e)-2347-176x ISSN (p) 2455-0450 crossref DOI: _https://dx.doi.org/10.18535/jmscr/v5i4.102

Jo IGM Publication

Journal Of Medical Science And Clinical Research

Disseminated Cryptococcosis in an Immunocompetent Adolescent

Authors

Archana Agrawal, Kanchan Thakur, Bindu Aggarwal, Prabjyot Sing SGRRIMH & S, Patelnagar Dehradoon, India-248001

Email: *drarchu1232@gmail.com*

Abstract

Disseminated cryptococcosis usually occurs in immunocompromised patients and is often fatal. Occasionally, it affects immunocompetent persons causing respiratory and CNS involvement primarily. We present a case which was initially misdiagnosed as disseminated tuberculosis and subsequently turned out to be disseminated cryptococcosis. Relatives refused for treatment and took LAMA discharge. Even in country with high prevalence of TB in patients of PUO especially in sputum negative cases other differentials like cryptococcosis should be considered after common causes are ruled out and tissue diagnosis should be sought.

Keywords: Disseminated cryptococcosis, immunocompetent, lymph node.

Introduction

Cryptococcosis is an invasive fungal infection by encapsulated yeast caused Cryptococcus neoformans with variable presentations ranging from mild focal pulmonary infection to life threatening disseminated infection or meningitis.^[1] systemic cryptococcal infection The can clinically masquerade and radiologically as tuberculosis and is not considered as first differential diagnosis especially in immunocometent host particularly in TB endemic country like India. Awareness of the disease and a high index of suspicion are crucial to arrive at both clinical and aetiological diagnosis of CM.

Case Report

16 year old apparently immunocompetent child presented with complaints of high grade fever with chills and rigors, cough with expectoration, decreased appetite and weight loss since 1 month. He also complained of abdominal pain in right hypochondriac region for last 10 days. His past history was not significant. History of exposure to pigeon's droppings was present as he used to play with them for hours daily. He was averagely built and well-nourished with weight of 48 kg and height of 168 cm and SMR staging V. On general examination he was febrile with temperature 102°F, heart rate 130/mt, respiratory rate 34/mt, mild pallor cervical lymphadenopathy was present. and Respiratory examination air entry was decreased mainly on right side and bronchial breathing heard with bilateral crepitation. Per abdomen examination revealed hepatospleenomegaly with liver span around 18cm. His investigations revealed Hb 11.4gm/dl, WBC12, 640/µl with N72, L17, M2E9, ESR 84 mm at 1st hour. MP, widal test, urine routine, were negative. Blood culture at 72 hours

JMSCR Vol||05||Issue||04||Page 20368-20370||April

and urine culture did not reveal any growth. Renal function were normal but hepatic functions deranged (SGPT 65 U/L, ALP 1411 U/L, GGT 1322 U/L. ANA and HIV negative,. Xray chest showed right perihilar adenopathy with consolidation, his sputum AFB and Monteux test was negative and FNAC showed inflammatory granuloma. Bone marrow aspiration did not reveal any lymphoreticular involvement. CECT chest showed multiple centrilobular nodules diffusely in bilateral lung parenchyma (fig. 1) with endobronchial spread giving tree in bud appearance. Patchy areas of lobular consolidation with fibro reticular thickening was seen bilaterally. Multiple necrotic mediastinal and perihilar lymph nodes seen.(fig.2) CECT abdomen revealed multiple enlarged dicrete to confluent non calcified necrotic, reteroperitoneal, pre paraaortic, peripancreatic, portocaval and mesenteric lymph nodes (fig 3) with cirumferential mural thickening in terminal ileum and ileocecal junction. Patient was initially started on iv ceftriaxone and vancomycin. Relatives were not willing for intraabdominal lymph node biopsy and cect chest and abdomen findings were in favor of disseminated koch's so 4 drug ATT started on day 4. High grade fever continued, on day 7 blood culture grew Cryptococcus neoformans. Family was counselled regarding diagnosis and further plan of management but because of economical constraints they did not consent further work up and management. To rule out coinfection with TB gene xpert for MTB/RIF was sent and report was

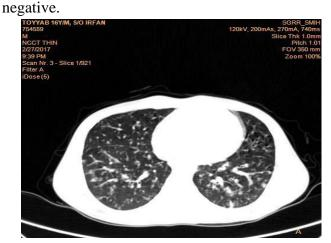

Fig. 1 cect chest showing multiple centrilobulr nodules in b/l lung parenchyma

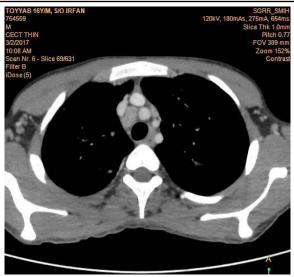

Fig 2. Cect chest Perihilar and perimediastinal lymphadenopathy with necrosis in few nodes

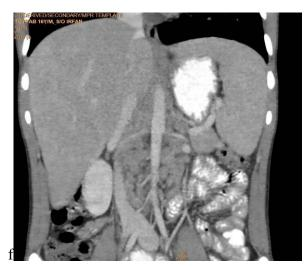

Fig 3 cect abdomen showing hepatospleenomegaly with reteroperitoneal lymphadenopathy.

Discussion

Cryptococcus neoformans is widely found in nature, including soil, dry pigeon droppings, vegetables, and fruits. History of exposure to pigeon's dropping is present frequently in patients with cryptoccosis but cannot be excluded in patients with no history of exposure to pigeon droppings. ^[1] Cryptococcosis is a subacute to chronic infection caused by the encapsulated yeast Cryptococcus neoformans, with variable presentation involving the respiratory system, central nervous system, skin, lymph nodes, and other organ. Although it can occur in immunocompetent patients, it commonly occurs in patients with impaired cell mediated immunity eg in patients with AIDS, DM, solid organ transplant

2017

JMSCR Vol||05||Issue||04||Page 20368-20370||April

2017

recepients, lymphoreticular malignancy. ^[2] CNS and lung are the primary site of involvement in immunocompetent patients^[3] In immunocompetent patients disseminated cryptococcosis with lymph node involvement is supposed to be uncommon previously although few cases are reported. Recently in a case series of china, ^[4] rate of abdominal cavity lymph nodes, liver, spleen involvement was more common than meningitis suggesting changing trends in clinical presentation or it might be because with increasing awareness of disease and better work up facilities diagnostic yield is increased.

Diagnosis of cryptococcal infection depends upon demonstration of growth of organisms in blood, other body fluid or tissue with characteristic biochemical reactions (urease, phenyloxidase) or demonstration of encapsulated yeast like organisms on India ink or PAS staining followed by positive mucicarmine or Masson Fontana staining. Disseminated cryptococcosis is defined by 1. A positive culture from at least two different sites or 2. A positive blood culture. ^[5] In our case it was very difficult to distinguish cryptococcal lymphadenitis from lymphoma and tuberculosis as parents did not allow for CT guided biopsy but blood culture report came to rescue. Unfortunately even after diagnosis we could not treat it as patient went LAMA discharge. To conclude awareness of the disease and maintenance of a high index of clinical suspicion is required to diagnose the disease timely. After diagnosis prompt workup and antifungal treatment as per ISDA guidelines is required.^[6]

Conclusion

The purpose of presenting this case is to highlight the importance of careful evaluation of pyrexia of unknown origin in reference to chronic cough particularly in tuberculosis endemic regions in resource limited settings.

References

 Baddley JW, Perfect JR, Oster RA, Larsen RA, Pankey GA, Henderson H, Haas DW, Kauffman CA, et al. Pulmonary cryptococcosis in patients without HIV infection: factors associated with disseminated disease. Eur J Clin Microbiol Infect Dis 2008; 27: 937-943.

- Chuang YM, Ho YC, Chang HT, Yu CJ, Yang PC, Hsueh PR. Disseminated cryptococcosis in HIV-uninfected patients. Eur J Clin Microbiol Infect Dis. 2008;27:307-10.
- J Gupta N, Sachdev A, Gupta D and Radhakrishnan N. Disseminated Cryptococcosis in an Immunocompetent Toddler. Indian Pediatr 2017;54:145-146.
- F.-L. LUO1,2, Y.-H. TAO1, Y.-M. WANG1, H. LI. Clinical study of 23 pediatric patients with cryptococcosis. European Review for Medical and Pharmacological Sciences. 2015; 19: 3801-3810.
- Bhawna Bhutoria Jain, Debdas Bose, Rajat Mondal, Sarbani Chattopadhyay Disseminated Cryptococcosis in an Immunocompetent Child. Turkish journal of pathology.2014.01230
- Perfect JR, Dismukes WE, Dromer F, Goldman DL, Graybill JR, Hamill RJ, et al. Clinical Practice Guidelines for the Management of Cryptococcal Disease: 2010 Update by the Infectious Diseases Society of America. Clin Infect Dis. 2010;50:291-322.