www.jmscr.igmpublication.org Impact Factor 5.84

Index Copernicus Value: 71.58

ISSN (e)-2347-176x ISSN (p) 2455-0450

crossref DOI: https://dx.doi.org/10.18535/jmscr/v5i10.105



The Study on the Prevalance of Retromolar Foramen of Adult Dried Mandibles in Uttarakhand Northern Region of India and Its Clinical Significance

Authors

Shikha Malik¹, Rajkumar², Kumud Dharwal³, Kamlesh⁴

¹Demonstrator, Glocal Medical College Super Specialty Hospital and Research Centre, Mirzapur Pole, U.P. 247122 India

²Assistant Professor, Glocal Medical College Super Specialty Hospital and Research Centre, Mirzapur Pole, U.P. 247122 India

³Professor & Head, Glocal Medical College Super Specialty Hospital and Research Centre, Mirzapur Pole, U.P. 247122 India

⁴Ph.D, Scholar, Glocal University Mirzapur Pole, U.P. 247122 India Corresponding Author

Dr Rajkumar

Assistant Professor, Glocal Medical College Super Specialty Hospital and Research Centre, Mirzapur Pole, U.P. 247122 India

Abstract

Aim and Objective: The current finding is about to observe the presence of retromolar foramen (RMF) bilaterally, on the right and on the left side and to look into the prevalance of RMF on retromolar triangle in cadaveric dry human mandible.

Materials and Methods: In this study all available 72 dry, fully ossified adult mandibles from the department of Anatomy, Shri Guru Ram Rai Institute of Medical and Health Sciences, Dehradun, Uttarakhand northernregion of India had been covered barring gender and age distinction. The mandibles were observed for the presence and absence of retromolar foramen.

Result: The retromolar foramen located at 24 (33.3%) of 72 mandibles of which 7 on the right side (9.7%),11 on the left side (15.2%),and 6 bilaterally (8%). From above statistics it is found that Retromolar Foramen located greater on Left side than the right side.

Conclusion: The knowledge about variations of the retromolar foramen is necessary for practising surgeons, it has been not properly mentioned in all textbooks so on this basis the presentstudy is achieved to consider the incidence of the retromolar foramen and its location in human mandibles.

Keyword: Dry adult mandible, Retro molar fossa, and Retro molar foramen.

Introduction

A mandible is one of the most variable bone in the body, consists of flat bones. The muscle mass and ligaments attached to the mandible gives shape and character to the mandible. The ramus of the mandible has the shape of a quadrangular bone

lamina. It has 2 surfaces and 2 condyles. The anterior aspect of the mandible, ramus begins as an extension of the indirect line. It is sharp and narrow, and medially borders the extramolar sulcus (at the buccal wall of the 3rd molar)¹.

JMSCR Vol||05||Issue||10||Page 29080-29083||October

The retromolar foramen (RMF) is an anatomical shape existing on the retromolar fossa. The retromolar fossa is a depression to the place it is projected into the buccinators muscle extending above the lateroalveolar canal, very essential from a clinical point of view because through this canal infections may pass to the 3rd molar easily.^{2,3}

Morphology of human mandible and its variations are very in dispensable for planning of a variety of surgical tactics like mandibular reconstruction, extraction of the 3rd molar additionally viewed as wisdom tooth and for set up of dental implants⁴. The mandibular place consists of this tooth, its helping factors and the adjoining soft parts, the lingual nerve and the elements of paralingual space. Posterior to the third molar there is a triangular retromolar triangle and retromolar fossa laterally⁵. These constructions are vulnerable to damage for the period of endodontic treatment and sagittal section osteotomy surgeries. Failures in the anesthesia through way of regional blockade of the inferior alveolar nerve are saying due to the presence of these foramina⁶. This foramen extend as canal into the body of the mandible and is considered as an anatomical variation. Clinically, this region is susceptible for passage of infections springing up in connection with the 3rd molar⁷. Ossenberg proven the importance of retromolar foramen as an anatomical landmark and cautioned that the frequency of the foramen varies in accordance to ethnic factors8. Though these variations in the incidence of the retromolar foramen are integral for the practising surgeons, It has been not stated and not properly documented in all textbooks. On this basis, the contempo-rary discover out about is accomplished to evaluate the incidence of the retro molar foramen in the human mandible and discuss the scientific aspects associated with the presence of this foramen.

Materials and Methods

Seventy-two Uttarakhand northern region Indian adult dried mandibles of unknown sex and age were studied at the Department of Anatomy, Shri Guru Ram Rai Institute of Medical and Health Sciences, Dehradun for the presence of retromolar foramen. The mandibles were observed for the presence of retromolar foramen (RMF) bilaterally (figure no. 3), on the right side (Figureno.1) and left side (Figure no.2) and to look into the prevalence of RMF on the retromolar triangle in the cadaveric dry human mandibles.

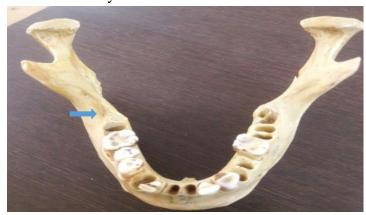

Fig 1: Retromolar Foramen (Right side)

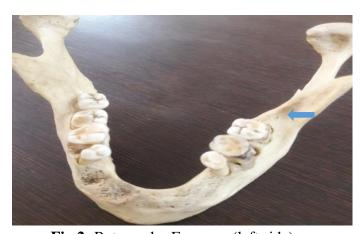

Fig 2: Retromolar Foramen (left side)

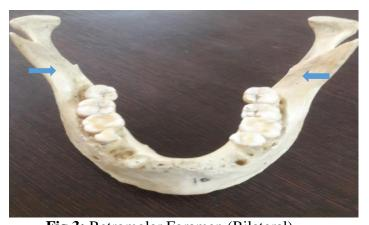

Fig 3: Retromolar Foramen (Bilateral)

Discussion

The retromolar foramen (RMF) is an anatomical structure present on the retromolar fossa along

JMSCR Vol||05||Issue||10||Page 29080-29083||October

with retromolar canal in Retromolar Triangle of mandible.72 human mandibles are examined in the present study for the presence or absence of retromolar foramen without gender and age distinction.

The present study shows the retromolar foramen located at 24 (33.3%) of 72 mandibles of which 7 on the right side (9.7%), 11 on the left side (15.2%), and 6 bilaterally (8%) Table no.1. From above statistics it is found that Retromolar Foramen located greater on Left side than the right side.

Previous study in dry mandibles and by cone beam computed tomography evaluation have revealed that the frequency of RMF ranges from 3.2% to 75.4%. The incidence of RMF located in the retromolar fossa, in our study was 33.3%, which is close to the value reported by Min-kyu park et al⁹ (33.6%) who did a study on Koreans. It is higher than what reported by Rossi¹⁰ et al 26.6% in Brazilian, but lower than that reported by Kawai et al¹¹ was 52% in Japanese. The incidences reported from Indian population are varying from 7.8 to 21.9%. The differences in the incidence of the RMF in these studies may be due to differential origin in Indian population.

In our study the greater frequency was found on the left side (15.2%). It was similar to the study reported by Motta-Junior et al¹² who did a study on Italians and Priya et al¹³ who did a study on Indians. However the studies of Han and Hwang14 and Narayana et al¹⁵, both reported greater frequency on the right side. There was no side preference for RMF as reported by Bilecenoglu and Tuncer16, Sawyer and Kiely¹⁷, Suazo et al18 and von Arx¹⁹.

Results

Table 1 Prevalence of Retromolar Foramen (n=72)

S. No.	Side	No. of Foramen	Percentage
1.	Right side	7	9.7 %
2.	Left side	11	15.2 %
3.	bilateral	6	8.3 %
4.	Total	24	33.3%

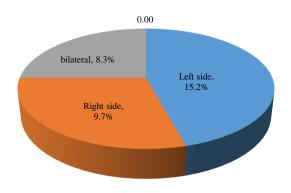

The retromolar foramen found in 24 (33.3%) of 72 mandibles of which 7 on the right side (9.7%),11 on the left side (15.2%),and 6 bilaterally (8.3%). From above data it is found that Retromolar Foramen found more on Left side than right side.

Conclusion

This finding about consequently without a doubt establishes the prevalance and significance of the retromolar canal. This study shows that the retromolar foramen and canal can be viewed every so oftenin routine dental surgery. Due to the neurovascular bundle passing throughit, the retromolar canal and foramen should be kept in mind for all anesthetic and surgical approaches regarding the retromolar vicinity and mandible.

Reference

- 1. M.Lipski,I.M.Tomaszewska, W. Lipska, G.J. Lis, K.A. Tomaszewski. The mandible and its foramen: anatomy, anthropology, embryology and resulting clinical implication. Folia Morphol.2013. vol.72, no.4, pp.285-292.
 - DOI: 10.5603/FM.2013.0048.
- 2. Ash M, Nelson S J. Wheelers dental anatomy, physiology and occlusion, 8th Ed, Elsevier, St Louis, MO. 2003; pp. 398.
- 3. Libersa JC, Francke JP, Boudin G, Goudaert M, Libersa C .Anatomical basis for the surgical approach to the dental roots. Anat Clin.1982.vol. 3: 221-227.
- 4. Claeys V. &Wackens G. Bifid mandibular canal: literature review and case report. Dentomaxillofac. Radiol. 2005; 34(1): 55-8.

JMSCR Vol||05||Issue||10||Page 29080-29083||October

- 5. Suazo Gic, Zavando Mda, and Smith Rl. Is the conduct of Serres an anatomical variation in adults. International Journal of Morphology. 2009; 27(1):43-47.
- 6. Sawyer D. R. & Kiely M. L. Retromolar foramen: A mandibular variant important to dentistry. Ann.Dent. 1991; 50(1): 16-8.
- 7. Libersa JC, Francke JP, Boudin G, Goudaert M, Libersa C. Anatomical basis for the surgical approach to the dental roots. AnatClin. 1982; 3: 221-227.
- 8. Ossenberg, N. S. Retromolar foramen of the human mandible. Am. J. Phys. Anthropol. 1987; 73(1): 119-28.
- Min Kyu Park, Sol Ji Ryu, Sung Ho Kim, Hyun Ho Kwak. Morphometric study of the Retromolar Triangle and Foramen in Korean Mandibles. Korean J Phys Anthropol.2014 Jun. vol. 27(2):65-70. DOI:http://dx.doi.org/10.11637/kjpa.2014. 27.2.65.
- 10. T Kawai, R Asaumi, I Sato, Y Kumazawa, T Yosue. Observation of the retromolar foramen and canal of the mandibles: a CBCT and macroscopicstudy. Oral Radiology. 2012. Vol. 28 (1): 1014.
- 11. Motta JuniorJ, Ferreira ML, Matheus RA, Stabile GAV. Forameretromolar: sua repercussão clínica eavaliação de 35 mandíbulassecas. Rev Odontol UNESP. 2012. Vol.41:164–168.
- 12. Priya R, Manjunath KY, Balasubramanyam V. Retromolar foramen. Indian J Dent Res. 2005. Vol.16: 15–16.
- 13. Han SS, Hwang YS. Cone beamCT findings of retromolar canals in aKorean population. SurgRadiolAnat. 2014. Vol.36:871–876.
- 14. Bilecenoglu B, Tuncer N. Clinicaland anatomical study of retromolarforamen and canal. J Oral Maxillofac Surg.2006. vol.64:1493–1497.
- 15. K Narayana, U A Nayak, W N Ahmad, J G Bhat, B A Devaiah. The retromolar foramen and canal in south Indian dry

- mandibles. European Journal of Anatomy. 2002; 6 (3): 141-146.
- 16. Suazo GI, Zavando MD, CantínLM. Retromolar canal and foramen prevalence in dried mandibles and clinical implications. Int J Odontostomatol. 2008. Vol.2:183–187.
- 17. Sawyer DR, Kiely ML. Retromolar foramen: a mandibular variant important to dentistry. Ann Dent. 1991; 50: 16-18.
- 18. Von Arx T, Hanni A, Sendi P, Buser D, Bornstein MM. Radiographic study of the mandibularretromolar canal: an anatomic structure with clinical importance. J Endod. 2011. Vol. 37:1630-1635
- 19. S A Athavale, M Vijaywargia, R Deopujari, S Kotgirwar. Bony and cadaveric study of retromolar region. People's Journal of Scientific Research.2013. vol. 6 (2): 14–18.