2016

www.jmscr.igmpublication.org Impact Factor 5.244 Index Copernicus Value: 83.27 ISSN (e)-2347-176x ISSN (p) 2455-0450 crossref DOI: http://dx.doi.org/10.18535/jmscr/v4i10.10



Journal Of Medical Science And Clinical Research

MRCP Vs ERCP in Evaluation of Obstructive Jaundice

Authors

Dr Anil Kumar¹, Dr Veena², Dr Shivani Gogi³, Dr Surender Alwala⁴, Dr Hanumath Prasad⁵, Dr Shanthi Sree⁶

^{1,2,3}Assistant Professor Gandhi Medical College, ^{5,6}Associate Professor Gandhi Medical College,

⁴Radiologist Yashoda Hospital

Corresponding Author

Dr Anil Kumar

Assistant Professor of Radiodiagnosis, Dept of Radiodiagnosis, Gandhi Medical College,

Secunderabad, Telangana, India

Email: nethikoppula@rediffmail.com, Phone: 9963465969, 9849743543

Abstract

Background & Objective: Patients with obstructive jaundice constitute significant proportion of patients presenting with jaundice at our hospital. In present study it is proposed to investigate primarily the diagnostic accuracy of MRCP and ERCP in defining etiology, level of obstruction in obstructive jaundice.

Methods: A prospective study conducted on 25 adult patients excluding paediatric population. A total of 17 male, 8 female subjects were evaluated in mean age group of 22 to 79 years. MRCP followed by ERCP was done in all patients.

Results: The study group was defined into 3 groups: Stone – group I, Neoplastic – Group II, Non- neoplastic-Group-III. MRCP and ERCP had a success rate of 100% & 83% respectively to identify calculi in group-I, 100% & 73% respectively to identify neoplastic disease process in group-II 100%& 75% respectively for identifying non–neoplastic cause in group-III.

Conclusion: Diagnostic accuracy of MRCP and ERCP are comparable while MRCP scores over ERCP in failed ERCP cases..MRCP has 100% sensitivity and 100% specificity in stone disease and can be used as noninvasive alternative to ERCP. ERCP has more therapeutic value compared to MRCP.

Keywords: Endoscopic retrogradecholangiopancreatography (ERCP), Magnetic resonance cholangiopancreatography (MRCP), calculi, stricture, obstructive jaundice.

INTRODUCTION

Jaundice refers to yellowish pigmentation of skin, sclera and mucosa due to raised plasma bilirubin (visible > 35 mol/L). Obstructive jaundice is strictly defined as due to a block in the pathway between the site of conjugation of bile in the liver cells and entry of bile into the duodenum through the ampulla. The block may be intrahepatic (at biochemical cellular or canalicular level) or extra hepatic in bile ducts. Extra hepatic obstruct-tion often termed as surgical jaundice can occur ar intrahepatic, porta-hepatic, suprapancreatic, intrapancreatic periampullary locations. Symptoms of obstructive jaundice include jaundice with or without pain,dark urine, pruritis, pale stools, weight loss, anorexia. Raised serum alkaline posphatase level is often seen. The role of imaging is crucial for detection of site, extent and cause of obstruction. In case of malignant obstruction, characterization and staging of tumour is crucial to decide optimal management.

Non-invasive indirect biliary imaging include sonography, MR cholangiopancreatography (MRCP), Endoscopic ultrasound (EUS), helical CT cholangiography (hCTC). Direct invasive biliary imaging include ERCP and PTC. Ultrasound has capability to detect dilated biliary radicals with 87-99% accuracy³ making it an ideal technique for initial screening with accuracy of 14-41.6%³ to detect cause of obstruction. CT/ hCTC is superior to ultrasound for detecting cause of obstruction.

Endoscopic retrograde cholangiopancreatography (ERCP) considered gold standard for biliary evaluation however is invasive and has technical failure rate of 5-15% with a small but significant (0.6-3%) risk of procedure induced pancreatitis, cholangitis, haemorrhage, perforation, bile leak.²⁰ Contraindications due contrast medium to reaction. difficult anatomy and post-operative status as well as difficulty in evaluating small children are other factors which limit the applications of this technique. In addition, it is difficult to assess the biliary anatomy proximal to a tight stricture with ERCP and distal to it on PTC.PTC has risk of sepsis, bile leak, bleeding.

MR cholangiopancreatography (MRCP) has emerged as accurate and non-invasive alternative to diagnostic ERCP⁶ for evaluation of biliary tract with a diagnostic accuracy comparable to ERCP in evaluation of both malignant and benign biliary diseases. Advantages of MRCP are no use of contrast, radiation, noninvasiveness, complication free, short examination time, multiplanar imaging usefulness in poor ERCP candidates. and Disadvantages include poor availability, cost. difficlulty with claustrophic subjects and aneurysmal clips.

AIMS AND OBJECTIVES

To evaluate clinical utility of Magnetic Resonance Cholangiopanreatography (MRCP) and Endoscopic Retrograde Cholangiopancreatography (ERCP) in defining the etiology, level of obstruction in obstructive jaundice patients.

MATERIALS AND METHODS

A Prospective study was conducted on 25 adult patients who presented to our institution over a period of 18 months with symptoms and signs of biliary obstruction and evidence of obstruction detected on routine Ultrasound/CT scan examination. Pediatric population, medical jaundice, cirrhosis was excluded from the study. Informed consent was obtained from all patients.

All patients underwent a detailed clinical history, examination and routine laboratory tests like haemogram and liver function test. All patients had initial USG examination of abdomen using ESOATE MY LAB. MRCP followed by ERCP examination was done subsequently. MRCP was performed on 1.5 T MR System (SIEMENS AVANTO) with breath holding & respiratory triggering. Localizers, HASTE Axial & Coronal, Axials & Coronals, 3D MIP Coronal TRUFI reconstructions were performed. ERCP with an aim to decompress the biliary system was done by an experienced gastroenterologist within a period of 24-48 hrs of MRI examination. Patients with suspected cholangitis were given antibiotic prophylaxis 1 hr before and 5 days after procedure.

MRCP and ERCP images were assessed by two different radiologists who were aware of main clinical indication for performing MRCP and ERCP examination but did not know the results of other diagnostic studies. Both source images and MIP reconstructed images were evaluated for intrahepatic and the extrahepatic ductal system.

The intrahepatic biliary system was evaluated for visualization of ducts in major hepatic quadrants. The extrahepatic ducts were evaluated for visualization, dilatation of hepatic ducts (right, left), hepatic duct confluence, CHD, CBD (proximal, middle, distal).

Dilatation criteria IHBR >2mm,CHD>6 mm, CBD>5-7mm,CDB post cholecystectomy state> 10mm Stones were diagnosed with MRCP when round, oval, or multi faced areas of signal void with or without a crescent sign were seen within the bile duct. Their number and location were noted. Stricture was diagnosed when there was a focal area of narrowing of biliary tree with or without proximal dilatation. Stricture was graded as short segment (length less than 1 cm) or as long segment (length > 1 cm). These were further graded according to Bismuth calssification. A malignant obstruction was considered when there was abrupt cut off with irregularity of distal narrow segment, proximal dilated biliary tree and filling defect with irregular margins. Benign strictures have short smooth margins.

RESULTS

Out of 25 patients evaluated, 17(68%) were male, 8(32%) were female. Age of study group ranged from 22-79 years of age. Most affected age group was 50-60 years mainly males and least affected was above 70 years of age. Clinical examination revealed wide range of signs and symptoms separately or in combinations. Jaundice (100%) & pruritis (92%) was most common complaint whereas fever (40%) was least common complaint. In these 25 patients, the total serum bilirubin ranged between 2.4 - 32.2 mg% with a mean of 20 mg%, Serum alkaline phosphatase ranged between 380-1240 IU/L with a mean of 560 IU/L and SGOT / SGPT level ranged between 20/15 IU to 70/35 IU with a mean of 35 / 19.1 IU. Most common cause of obstruction was choledocholithiasis (24%) followed by cholangiocarcinoma (20%), Hepatocellular carcinoma, Carcinoma gall bladder, primary sclerosing cholangitis, Hydatid cyst, periampullary mass were least common (4%). Patients were categorized into 3 groups-I-stone, II-neoplastic, III-nonneoplastic groups. Neoplasia was predominant (44%), followed by nonneoplastic (32%) &stone disease(24%) respectively. Alternatively patents were classified into various entities-congenital, aetiologic inflammatory, neoplastic, postoperative, traumatic. Predominance of inflammatory cause was followed by neoplastic cause. Cholangiocarcinoma (20%) was most common cause of malignant obstructive jaundice and choledocholithiasis (24%) was commonest benign cause. A single case of psot operative stricture in a patient of carcinoma stomach was seen.

TABLE –1	Comparison	of	MRCP	&	ERCP
Success Rate.					

	MRCP		ERCP		
Cause of obstruction	No.of cases(n)	Success rate(%)	No.of cases(n)	Success rate(%)	
Calculous obstruction	6	100	5	83	
Neoplastic obstruction	11	100	8	73	
Nonneoplastic obstruction	8	100	6	75	

ERCP failed in one case of stone disease due to difficult cannulation of CBD.ERCP could not be done in three cases of neoplastic obstruction due to active hemorrhage when common bile duct was cannulated. ERCP could not be done in two cases of nonneoplastic obstruction due to difficult cannulation of terminal CBD.

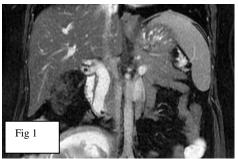

Fig 1-Cor FISP image showing dilated extrahepatic CBD with distal CBD calculus & cystic duct calculus

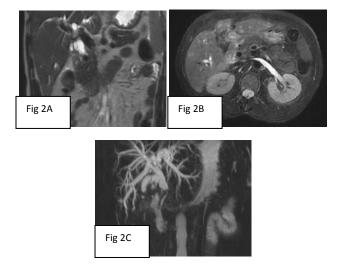

Fig 2-Coronal HASTE image showing dilated extrahepatic CBD with mid CBD calculus. Axial FISP image showing CBD calculus. Coronal MIP image showing dilated intra & extrahepatic biliary system with meniscus sign corresponding to calculus and normal distal CBD.

2016

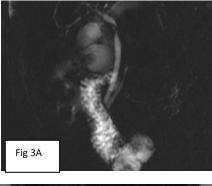

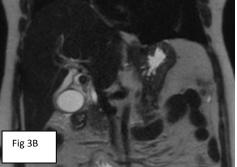

Fig 3-Coronal MIP image showing extrinsic narrowing at proximal CBD. Coronal HASTE image showing calculus at Gall bladder neck causing extrinsic narrowing- MIRRZZI phenomenon.

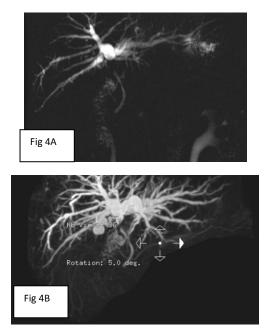

Fig 4-Coronal MIP &3D images showing abrupt narrowing/cutoff at CHD with dilated intrahepatic biliary radicles in Klatskin type II tumor.

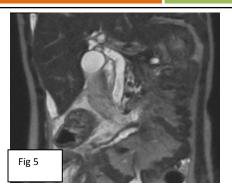

Fig 5- Coronal HASTE image showing dilated extrahepatic CBD due to pancreaticobiliary junction stricture, dilated main pancreatic duct with intraductal calcifications - chronic pancreatitis.

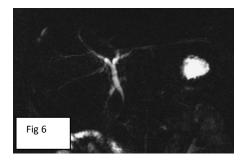

Fig 6- Coronal MIP image showing mildly prominent CBD with smooth distal CBD stricture - acute focal pancreatitis at head region.

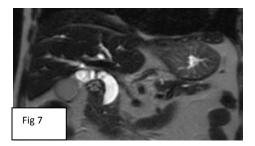

Fig 7-Coronal HASTE image showing dilated extrahepatic CBD due to abrupt benign stricture at terminal CBD.

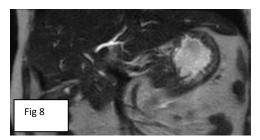

Fig 8-Coronal HASTE image showing minimally dilated left duct with smooth narrowing of CHD - Benign CHD stricture.

2016

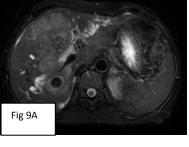

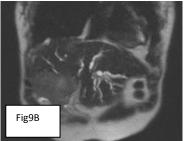

Fig 9-Axial FISP image showing large mass in gall bladder fossa region extending upto hilum, narrowing of right hepatic duct, right portal vein branch Coronal HASTE image showing mass in gall bladder fossa region with intrahepatic biliary dilatation.

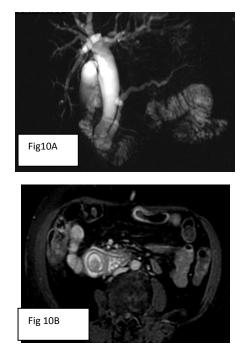

Fig 10-Coronal MIP image showing dilated CBD, MPD (double duct sign).Axial image showing mass in region terminal CBD-Biopsy proven low grade periampullary adenoma.

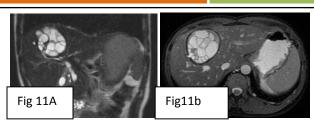

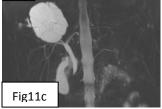

Fig 11-Coronal HASTE image showing Hydatid cyst in segment VIII close to right hepatic duct Axial TRUFI image showing site of rupture along lateral margin of cyst. Coronal MIP showing intrahepatic biliary dilatation lateral to cyst.

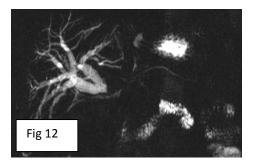

Fig 12-Coronal MIP image showing dilated biliary system with abrupt postoperative stricture at hilum in postoperative case of Ca stomach.

DISCUSSION

While evaluating a patient with obstructive main of jaundice, the aim radiological investigations is to confirm the presence of bile duct obstruction and to accurately define its site and cause. In cases of malignant obstruction, delineation of extent of disease and assessment of tumor resectibility are important to plan the appropriate treatment. While ultrasound is an excellent modality to confirm or exclude presence of biliary obstruction, its ability to determine the site and the cause of obstruction is not good because of obscuration of CBD by overlying colonic gases and due to inability to distinguish dilated obstructed system from dilated nonobstructed system which can result from recent passage of a stone or in post cholecystectomy status and old age. In the present study, US could

predict the site of obstruction correctly in all 25 patients and also defined the cause in 60 % (15/25) of the cases.

Though CT has also been used to evaluate the patients of obstructive jaundice because of its accuracy compared to higher US. direct cholangiography (ERCP / PTC) is often required before planning a definitive therapy. Since its development in the 1970s, endoscopic retrograde cholangiopancreatography (ERCP) has occupied a unique position as a diagnostic modality for the diagnosis and management of obstructive Anatomical abnormalities such as jaundice. papillary stenosis, pancreatic divisum, duodenal diverticulum, biliary stricture, Billroth II or Roux en Y anastomosis, duodenal stricture and annular pancreas, all can contribute to the technical failure²⁴

ERCP has high accuracy to diagnose the presence , site and cause of obstruction. Stake et al^4 evaluated 101 patients of obstructive jaundice with ERCP. ERCP could correctly rule out obstruction in 10 and confirm obstruction in 91 cases (100%) but cause could only be correctly diagnosed in 79 out of 101 cases. This was attributed to incomplete filling of intrahepatic ducts with ERCP. Authors suggested that in cases of complete obstruction both ERCP and PTC are complementary and can better define cause of obstruction. In the present study, ERCP was successful in 19/25 patients and was unsuccessful in six patients due to failure of cannulation of papilla with active bleeding. Lee et al^2 showed 71% sensitivity, 92% specificity and 88% accuracy of ERCP in differentiating benign versus malignant obstruction. The potential pitfall of ERCP lies in the fact that infiltrative malignancies not associated with significant mass effect may result in smooth appearance of the strictured segment which may stimulate benign lesion. In our series ERCP related complications were seen in 3/25 patients who underwent ERCP examination where 2 patients of cholangiocarcinoma / Klatskin tumor suffered from severe hemorrhage and another patient of chronic pancreatitis developed severe cholangitis . A good delineation of biliary

tree could not be achieved in few patients in our series due to degree of biliary obstruction and avoiding injection of more contrast to prevent cholangitis Hence this could explain slightly poor diagnostic accuracy of ERCP in our study.

In view of the potential pitfalls and complications of ERCP, there has been a constant search for evolving a non invasive technique which could obviate the need for ERCP and PTC. MRCP with newer techniques like HASTE, TRUFI allow high resolution images, short imaging time, low respiratory artefacts

Diagnostic accuracy of MRCP with respect to the determination of presence of obstruction varies from 94 to 100%^{8,11}. Our results revealed that MRCP was excellent for confirming the presence, level and etiology of biliary obstruction in all 25 (100%) patients. Not only MRCP was 100% accurate in demonstrating the presence of obstruction, it was also superior in visualizing the dilated IHBRs and the hepatic ducts proximal to the obstruction in all 25 patients. Similar observations have been reportedly by Yeh et al⁷ where they could diagnose the ductal dilatation in 100% of the cases and showed biliary tree cephalad to stenotic site in all cases.

Choledocholithiasis as a cause of obstruction was seen in 24% patients and was the most common cause of obstruction in our series.(Fig1.2.3) For MRCP to be accepted as an alternative to diagnostic ERCP, however, its sensitivity and specificity in the setting of suspected choledocholithiasis must at least equal those of ERCP. The determination of sensitivity and specificity of ERCP in the diagnosis of choledocholithiasis is difficult becase the ERCP is considered the standard of reference for common bile duct stone detection. In an analysis of 72 patients studied with intraoperative cholangiography and ERCP, Frev et al²⁶ found a sensitivity of 90% and a specificity of 98% for ERCP in the setting of choledocholithiasis. Recent studies focusing the role of MRCP in the detection of common bile duct stones yielded sensitivities of 90-100% and specifities of 92-100%, matching and, in most cases, exceeding those of ERCP^{12,17,19}. Positive

predictives value range from 96-100% ^{12,17,19}. Equally important as the sensitivity, specificity, and positive predictive value of MRCP is its negative predictive value, which ranges from 96-100% ^{12,17,19}. Therefore, if an MRCP is interpreted as negative for common duct stones then one can avoid the performance of a diagnostic ERCP in most cases.

In our series MRCP had 100% sensitivity &100% specificity to detect presence of stone disease. ERCP failed in one case due to difficult cannulation. Sensitivity of MRCP decreases as size of stone decreases 67-100% for stone> 10mm,89-94% for stone6-10mm,33-71% for stone<6mm.3DMRCP has sensitivity, specificity, accuracy of 100%, 99%,99% respectiviely for stones>6mm .MRCP was more effective to locate small calculi with sensitivity of 100% and superior to ERCP to localize multiple calculi in our study. Air bubbles can mimic calculi on ERCP leading to overestimation. Papillary tip/distal CBD calculi missed on USG can be effectively located on MRCP/ERCP equally. In proximal CBD/CHD calculi sensitivity & specificity of MRCP, ERCP are almost same. Both MRCP, ERCP cannot detect composition of calculi.

Cholangiocarcinoma as second common cause of obstruction was seen in 20% patients in our series. In present study MRCP could correctly diagnose all 5 patients of cholangiocarcinoma (100% accuracy), whereas ERCP could not be done in one patient of cholangiocarcinoma due to active bleeding . MRCP was useful in delineating extent of tumor, identify isolated lobar hepatic ducts useful for planning surgical intervention.

Klatskin tumour as cause of obstruction was seen in 3(12%) patients.(Fig4) In contrast to ERCP, MRCP is particularly advantageous because it depicts the ducts located proximal and distal to a high grade obstruction and identifying multisegmental obstruction of intrahepatic ducts that are not opacified at ERCP. The identification of isolated obstructions is helpful in providing a road map for planning percutaneous interventions.^{11,15}. In our series MRCP showed equivalent results with ERCP in two cases. However in one case ERCP could not be performed due to active hemorrhage during cannulation. Yeh et al (2000)⁷, also reported higher sensitivity, specificity and diagnostic accuracy of MRCP in diagnosing Klatskin tumor. In their study 85% patients with Klatskin tumour could be correctly diagnosed by MRCP, compared to 71% by ERCP. MRCP missed diagnosis in few patients due to presence of concomitant hepatolithiasis located cephalad to the hilar Cholangiocarcinoma.

Pancreatitis was seen in 12% patients with jaundice in our study group. Two patients with pancreatitis pancreatico-biliary chronic had junction stricture with dilated CBD.(Fig5) One patient with acute focal pancreatitis at head region developed smooth distal CBD benign stricture. (Fig6) MRCP is accurate in detecting ductal dilatation, strictures, stones, pseudocysts, thora-10,12,18 copancreatic fistulas In addition to depicting morphologic changes of chronic pancreatitis, recent studies reveal the utility of MRCP in assessing functional abnormalities of exocrine pancreas 9,14,16 . In one study by Takehara etal²⁸ agreement by two different readers between MRCP and ERCP was 83 % to 92% in cases of ductal dilatation, 70% to 92% in case of ductal narrowing, and 92% to 100% in case of filling defects.

In our study 12% patients were diagnosed has benign stricture. MRCP showed same results as ERCP in one patient . In one patient MRCP diagnosed as left hepatic duct stricture, ERCP over estimated the length of length of stricture with extension into common hepatic duct due to insufficient entry of contrast.(Fig8)In another case MRCP diagnosed as terminal CBD stricture, but ERCP failed because of difficult cannulation. (Fig7) MRCP is less sensitive in differentiating benign from malignant stricture since finer imaging details like mural irregularity, ductal asymmetry, abrupt / gradual tapering, double duct sign used as criteria are not always reliable. We also demonstrated a benign hilar stricture in a late post operative case of carcinoma stomach.(Fig12) In our series one patient was diagnosed as having primary sclerosing cholangitis (PSC) by MRCP.

2016

ERCP was performed two times (first there was a failure to cannulate CBD due to tight stricture, second there was an incomplete study due to insufficiency of contrast entering the biliary tree due to multiple strictures). MRCP is able to depict the subtle ductal abnormalities that characterize PSC which include mural irregularities, strictures and diverticular outpouching ^{13,27}.In preliminary study of 34 PSC patients and 68 age matched controls with hepatobiliary diseases other than PSC, MRCP was shown to have a sensitivity of 88%, a specificity of 97%, a positive predictive value of 94% and negative predictive value of 94% in the diagnosis of PSC.¹³. This same study, however, noted that ERCP may be required to establish the diagnosis of PSC early in the course of the disease when ductal abnormalities are minimal and late in the course of the disease when the ducts are distorted by cirrhosis. In addition, ERCP is the study of choice if there is a need for therapeutic intervention such as stent placement or stricture dilation. Conventional MR performed in association with MRCP provides useful information regarding the presence of cirrhosis and portal hypertension in PSC patients. This represents an advantage when compared with ERCP.

Jaundice is present in 19-40% of hepatocellular carcinoma (HCC) at the time of diagnosis. Obstructive jaundice in HCC can result due to ductal obstruction by tumour thrombi, haemobilia, tumour compression or tumour infiltration. We encountered 1 patient of HCC who presented with obstructive jaundice. MRCP could exactly define the tumour extension into the confluence in this case, whereas ERCP failed to define the exact extension due to non filling of the ductal system beyond obstruction.

Carcinoma gallbladder usually manifests as a intraluminal polypoidal mass, or bulky exophytic mass infiltrating the adjacent liver parenchyma. On ERCP the gall bladder per se is usually not opacified because of the concomitant obstruction of the cystic duct due to tumour infiltration and mimics Klatskin tumour on ERCP images. But, MRCP when combined with cross sectional MR imaging, can demonstrate filling defect within gall bladder due to the presence of growth as well as its peri-hilar extension if any simultaneously. In one pateint MRCP revealed GB fossa mass infiltrating into hilum causing narrowing of right hepatic duct, right branch of portal vein with intrahepatic biliary dilatation but ERCP could not be done due to active bleeding (Fig9).

In one case of periampullary adenoma MRCP showed equivalent results to ERCP, but biopsy was required to confirm diagnosis. Ampullary lesions may be missed on MRCP due to bowel gas obscuration and terminal CBD may be difficult to cannulate on ERCP due to extrinsic compression. (Fig10)

In one case of hepatic hydatid cyst MRCP showed site of cyst rupture with few dilated biliary radicles adjacent to cyst suggesting biliary communication. (Fig11)

CONCLUSIONS

MRCP provides a noninvasive means to detecting common bile duct stones. If MRCP is interpreted as negative for common bile duct stones, diagnostic ERCP can be avoided in most cases. MRCP replaces ERCP in diagnosing neoplastic diseases as it provides extent and stage of the disease – an important factor in determining resectibility especially when it is combined by Triphasic CECT Abdomen. Diagnostic yield of MRCP scores over incomplete / failed ERCP. ERCP has more of a therapeutic than diagnostic value.

BIBLIOGRAPHY

- 1. WallNER bk Schumacher KA, Weidenmaier W, et al. Dilated biliary tract: evaluation with MR cholangiography with a T2 weighted contrast enhanced fast sequence. Radiology 1991; 181 : 805 – 808.
- Lee MG, Jeong YK, Kim MW, et al. MR cholangiopancreatography of the pancretobiliary diseases: Comparison of single shot RARE and multi slice Haste sequences. AM J Roentgenol. 1998; 171: 1539-1545.

2016

- L. Khandelwal N. Suri S, Kataria S. et al. Ultrasound in obstructive jaundice Indian J. Gastroente-rology, 1990; 9: 51-53.
- Staki K, Cho K, Tatsumi S, et al. Evaluation of cholangiographic procedures in diagnosis of obstructive jaundice. Am. Surg. 1981; 47: 387-392.
- Hall Craggs M, Allen C, Owens C, et al. MR cholangiography : Clinical evaluation in 40 cases. Radiology. 1993; 189:423-427.
- Soto A. Barish AM. Yucel EK, et al. MR cholangiography comparison with ERCP. Gastroenterology. 1996 ; 110:589-597.
- Ta Sen Yeh, Yi-Yin Jan, Jeng Hwer Tseng et al Malignant perihilar biliary obstruction Magnetic Resonance cholangiographic findings. Am J of Gastroenterology 2000; 95 (2): 432.
- Alcaraz MJ, De la Morenene EJ, Polo A et al. A comparative study of magnetic resonance cholangiography and direct cholangiography Rev Exp Enferm Dig 2000 July; 92 (7) 423-42.
- Cappeliez O, Delhaye M, Deviere J, et al. Chronic pancreatitis ; evaluation of pancreatic exocrine function with MR pancreatography after secretin stimulation. Radiology 2000 ; 215 : 358-64.
- Fulcher AS, Capps GW, Turner MA. Thoracopancre-atic fistula ; clinical and imaging findings. J Comput Assist Tomogr 1999; 23 : 181-7.
- Fulcher AS, Turner MA. HASTE MR cholangiography in the evaluation of hilar cholangiocarcinoma. AJR 1997; 169: 1501-5.
- 12. Fulcher As, Turner MA, Capps GW, Zfass AM, Baker KM. Half-Fourier RARE MR cholangiopancreatography in 300 subjects Radiology 1998 ; 207 : 21-32.
- Fulcher AS, Turner MA, Franklin KJ, et al. Evaluation of primary sclerosing cholangitis with magnetic resonance cholangiography : a case control study. Radiology 2000 ; 215 : 71-80.

- 14. Heverhagen JT, Muller D, Battmann A, et al. MR hydrometry to assess exocrine function of the pancreas ; initial results of noninvasive quantification of secretion. Radiology 2001 ; 218 : 61-7.
- 15. Lopera JE, Soto JA, Munera F. Malignant hilar and perihilar biliary obstruction : use of MR cholangiography to define the extent of biliary ductal involvement and plan percutaneous interventions. Radiology 2001 ; 220 : 90-6.
- 16. Manfredi R, Costamagna G, Brizi MG, et al. Severe chronic pancretitis versus suspectted pancreatic disease; dynamic MR cholangiopancreatography after secretin stimulation. Radiology 2000; 214: 849-55.
- 17. Reinhold C, Taourel P, Bret P, et al. Choledocholithiasis; evaluation of MR cholangiography for diagnosis. Radiology 1998; 209: 435-42.
- 18. Sica GT, Braver J, Cooney MJ, et al. Comparison of endoscopic Retrograde Cholangiography with MR cholangiopancreatography in patients with pancreatitis. Radiology. 1999; 210: 605-10.
- 19. Soto JA, Barish MA, Alvarez O, et al. Detection of choledocholithiasis with MR cholangiography; comparison of threedimensional fast spin-echo and single –and multisection half-Fourier rapid acquisition with relaxation enhancement sequences. Radiology. 2000; 215: 737-45.
- 20. Masci E, Toti G, Mariani A, et al. Complications of diagnostic and therapeutic ERCP; a prospective multi-centre study. Am J Gastroentrol 2001;96: 417-23.
- Laing FC. The gall bladder and bile ducts. In : Rumack CM, Wilson SR, Charboneau JW, editors. Diagnostic ultrasound. 2nd edition. St. Louis : Mosby-Year Book ; 1998.p. 175-223.
- 22. Mitchell SE, Clark RA. A comparison of computed tomography and sonography in choledocholithiasis. AJR 1984 ; 142 : 729-33.

- 23. Cohen SA, Siegel JH, Kasmin FE. Complications of diagnostic and therapeutic ERCP. Abdom Imaging 1996; 21: 385-94.
- 24. Cotton PB, Chong WK. Complications of endoscopic retrograde cholangiography and theraphy. In : Silvis SE. Rohrmann CA, Ansel HY, editors. Endoscopic retrograde cholangiopancreatography. New York : Igaku-Shoin ; 1995. p. 446-50.
- 25. Sherman S, Lehman GA. ERCP and endoscopic sphincterotomy induced pancreatitis. Pancreas 1991; 6: 350-67.
- 26. Frey CF, Burbige EJ, Meinke WB, et al. Endoscopic retrograde cholangiopancreatography. AM J Surg 1982 ; 144 : 109-14.
- 27. MacCarty RL, LaRusso. NF, Wiesner RH, et al. Primary sclerosing cholangitis; findings on cholangiography and pancreatography. Radiology. 1983; 149: 39-44.
- 28. Takehara Y, Ichijo K, Tooyama N, et al. Breath-hold MR cholangiopancreatography with a long-echo-train fast spinecho sequence and a surface coil in chronic pancreatitis. Radiology. 1994; 192: 73-8.